BENEFIT OF VIDEO-ASSISTED THORACIC SURGERY IN THE EMERGENCY OF A COMPLICATED POSTPARTUM DIAPHRAGMATIC HERNIA

FACUNDO N. ALVAREZ PADILLA¹, OSCAR D. BROSUTTI²

¹Sevicio de Cirugía Torácica, ²Servicio de Cirugía General, Sanatorio Santa Fe, Santa Fe, Argentina

Abstract Diaphragmatic hernia during pregnancy or puerperium are rare entities that, in the event of a complication, represent a life-threatening emergency for both mother and the unborn child. Resolution in many cases requires a combined access through the thoracic and abdominal cavity to manage the complications of necrosis and/or perforation of an abdominal viscera. To treat the thoracic cavity, thoracotomy is the most described approach. Even more, the minimally invasive access by video-assisted thoracic surgery (VATS) is not widely referenced in the literature despite its clear benefits of this technique in the recovery of patients, even in emergencies. We present the case of a postpartum right diaphragmatic hernia, complicated by necrosis of the colonic wall, treated by combined VATS approach and laparotomy in the emergency.

Key words: diaphragmatic hernia, pregnancy, postpartum, video assisted thoracic surgery

Resumen Beneficio de la cirugía torácica video-asistida en la emergencia de una hernia diafragmática posparto complicada. Las hernias diafragmáticas durante el embarazo o puerperio son entidades raras que, en caso de complicación, representan una emergencia potencialmente mortal tanto para la madre como para el feto. La resolución en muchos casos requiere un acceso combinado a través de la cavidad torácica y abdominal para manejar las complicaciones de la necrosis o perforación de las vísceras abdominales. Para tratar la cavidad torácica, la toracotomía es la vía más descrita. Más aún, el acceso mínimamente invasivo mediante cirugía torácica video-asistida (VATS) no está ampliamente referenciado en la literatura a pesar de los claros beneficios de esta técnica en la recuperación de los pacientes, incluso en emergencias. Presentamos el caso de una hernia diafragmática derecha posparto, complicada por necrosis de la pared colónica, tratada combinado VATS y laparotomía en la urgencia.

Palabras clave: hernia diafragmática, embarazo, puerperio, cirugía torácica video-asistida

Complicated diaphragmatic hernias (DH) during pregnancy are a life threatening entity. Since first description in 1913 by Muller, it continuous to be an uncommon complication during pregnancy and puerperium¹. The underlying cause may be a congenital or traumatic diaphragmatic defect in adults who may have gone undetected for many years. During pregnancy, abdominal viscera are displaced within the thorax because of the growth of the uterus. Incarceration and ischemic complication of herniated viscera are some consequences of this displacement²⁻⁴. Most cases described in literature occur during the pregnancy period and required an urgent cesarean procedure. In other cases, diagnosis is made at puerperium. Complicated DH represents a surgical emergency with high morbidity and mortality for mother and baby^{1, 2, 5}.

Received: 20-X-2020

Accepted: 11-I-2021

Postal address: Facundo N. Alvarez Padilla, Belgrano 3055, 3000 Santa Fe, Argentina e-mail: facundoalvarezpadilla@gmail.com Both diagnosis and management of this patient is challenging, and when visceral complication is suspected immediate surgery is indicated. Operative approaches described include laparotomy, thoracotomy, laparoscopic repair or combinations, but we did not find any mention of video-assisted thoracic surgery (VATS). However, VATS may also be an option, alone or in combination with abdominal procedure, with the advantages of a minimally invasive technique in its recuperation.

We present the case of a woman with a postpartum right sided diaphragmatic hernia, with large bowel necrosis, that was treated by combination of VATS and laparotomy in the emergency. She had a misdiagnosed diaphragmatic hernia that started to be symptomatic at immediate puerperium and complicated 3 months after the birth of her baby.

Clinical case

A 43-years-old woman admitted to emergency department with complaints of right-side chest and shoulder pain that worsen intensity in the previous 12 hours, associated with nausea and vomiting in the last 3 hours, with no pathology antecedents or trauma history. She had a child 3 months before by natural birth and referred that during puerperium period she started to feel right side shoulder pain. She sought medical advice several times in different emergency departments and analgesics were the only treatment in all cases. At physical exams, she only presented tachycardia and mild tenderness in the upper abdominal region. The emergency department decided to perform a thoraco-abdominal CT instead of conventional x-rays, attending to the medical record of the patient.

CT showed a right sided diaphragmatic hernia with colonic contents in the right hemithorax. Large bowel had signs of distention with a hydro-aerial level inside. It also presented an associated pleural effusion (Fig. 1a-b). As another relevant findings, the laboratory demonstrated white blood cell count of 17 000/ml and mild hypokalemia.

According to the CT findings, we decided on an immediate surgical intervention due to the suspicion of potential perforation of the colonic loop. As the patient was clinically stable, we explored the thoracic cavity first. A right-side bi-portal VATS was performed. A 3-4 cm utility incision was made at the 6th intercostal space between anterior and middle axillary line, and a second 10 mm camera port was put at the 9th intercostal in posterior axillary line. An incarcerated colonic hernia with necrosis of the wall was confirmed. VATS allows us to free pulmonary and pleural adhesions without touching colonic wall, then to take samples of serohematic pleural effusion and finally to wash pleural cavity with saline solution. Diaphragmatic ring enlargement was also performed to free incarcerated colonic loop by the use of VATS. No hemodynamic repercussion was verified during selective lung ventilation.

After VATS, an upper midline laparotomy was made. Semiology of abdominal cavity verified the presence of a right sided diaphragmatic hernia in anterior position (Fig. 1d). The bowel loop was reduced by gently dissection. A right hemicolectomy was necessary because of the necrotic-non perforated colonic wall (Fig. 1c). A two folds handed side to side anastomosis was performed and two latex drainages were left in the cavity. The 5 cm diaphragmatic defect was closed primarily with a non-interrupt 1-0 two folds non absorbable suture.

The patient had a post operatory period without complications. Food tolerance and diet started at the 4th day, and institutional discharge was given at day 7th. Four months later, she is in good health.

Discussion

Diaphragmatic hernias complicating pregnancy and postpartum are not a common problem. A 2018 review by Reddy et al⁶ described 56 cases in which only 13% of them were right sided diaphragmatic hernia, while a 20% were presented during labor or postpartum. Diaphragmatic hernias are classified as congenital, traumatic or hiatus^{1,3}. Their etiology in pregnancy or postpartum may be difficult to certify, although a postero-lateral defect supports

Fig. 1.– a) CT coronal image, it can be seen the pedicle and the colonic loop through diaphragmatic ring, b) CT axial image with dilated colonic loop in thoracic cavity and loculated pleural effusion, c) Hemicolectomy surgical piece, d) Ring of diaphragmatic hernia, anterior to the liver

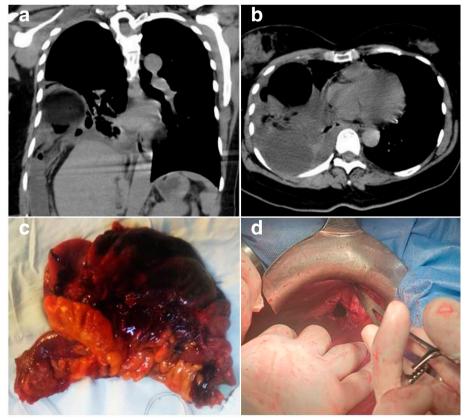

congenital origin and a traumatic history orients to an acquired hernia as possible diagnostics¹. However, there is an important number of hernias without relevant data for diagnostic. Consistent with this, Chen et al.³ described a 30% of unknown etiology in their review. This is the case of our patient who did not refer any relevant antecedent that could classify her hernia etiology.

Not only diagnostic is difficult, but also treatment. Most patients require urgent surgery during pregnancy and it represents a life-threatening condition for both mother and baby. Uncomplicated DH cases that are diagnosed during the postpartum period must be treated prior to a new pregnancy in order to avoid future complications^{3,7}.

There are several surgical access being laparotomy the most commonly used. Other approaches like laparoscopy or combinations like laparotomy/laparoscopy with thoracotomy have also been described. Minimally invasive techniques have well known benefits that may have an impact on postoperative. However, laparoscopic repair represents approximately 1% of repairs performed⁸. Even more, we could not find in our searching descriptions of VATS use to treat this condition in the emergency. Julien et al⁹, in their case report exposed the benefits of lateral decubitus and minimally invasive technique to treat a right diaphragmatic hernia. They also mentioned the possibility of using thoracoscopy if necessary, although they did not performed a thoracic procedure in their patient. VATS allows us to free adhesions, the aggressive wash of the pleural cavity and also hernia repair if it is possible with a better postoperative recovery. In our case, we did not treat hernia ring because of the high risk of perforation due to necrotic wall of the organ.

As we describe here, VATS and their variants (conventional, bi-portal or mono-portal) could be an option to board these patients. When VATS is performed first as a combined access, it could allow better manipulation of ischemic or necrotic organs with minimum risk of rupture during hernia reduction, avoiding thoracic contamination. In our case, we first decided to performed a bi-portal VATS and liberate all colonic adhesions without touching the necrotic viscera, then take samples of pleural fluid, wash pleural cavity and finally enlarge hernial ring for a better reduction through the laparotomy access.

In conclusion, VATS could be an option instead of thoracotomy to treated thoracic cavity in the management of complicated diaphragmatic hernias during pregnancy and puerperium. VATS has shown to be a secure procedure in trained hands, with well-established benefits against thoracotomy. With time, more examples of minimally invasive techniques to manage this pathology might arise and VATS could become a standard approach for these patients.

Conflict of interest: None to declare

References

- Eglinton TW, Coulter GN, Bagshaw PF, Cross LA. Diaphragmatic hernias complicating pregnancy. *ANZ J Surg* 2006; 76: 553-7.
- Sano A, Kato H, Hamatani H, et al. Diaphragmatic hernia with ischemic bowel obstruction in pregnancy: report of a Case. Surg Today 2008; 38: 836-40.
- Chen Y, Hou Q, Zhang Z, Zhang J, Xi M. Diaphragmatic hernia during pregnancy: A case report with a review of the literature from the past 50 years. *J Obstet Gynaecol Res* 2011; 37: 709-14.
- Kaloo PD, Studd R, Child A. Postpartum diagnosis of a maternal diaphragmatic hernia. *Aust N Z J Obstet Gynaecol* 2001; 41: 461-3.
- 5. Luu TD, Reddy S, Miller DL, Force SD. Gastric rupture associated with diaphragmatic hernia during pregnancy. *Ann Thorac Surg* 2006; 82: 1908-10.
- Reddy M, Kroushev A, Palmer K. Undiagnosed maternal diaphragmatic hernia - a management dilemma. *BMC Pregnancy and Childbirth* 2018; 18: 237-41.
- Ngai I, Sheen J-J, Govindappagari S, Garry DJ. Bochdalek hernia in pregnancy. *BMJ Case Reports* 2012; 10:1136-8.
- Wieman E, Pollock G, Moore T, Serrone R. Symptomatic right-sided diaphragmatic hernia in the third trimester of pregnancy. *JSLS* 2013; 17: 358-60.
- Julien F, Drolet S, Lévesque I, Bouchard A. The right lateral position for laparoscopic diaphragmatic hernia repair in pregnancy: technique and review of the literature. J Laparoendosc Adv Surg Tech A 2011; 21: 67-71.